CLASSIFICATION AND MANAGEMENT OF POSTBURN SCARRING

FOUAD GHAREEB,FRCS, MD
PROFESSOR OF PLASTIC AND CRANIOFACIAL SURGERY

MORPHOLOGICAL CLASSIFICATION OF SCARS :

* 1- HYPERTROPHY.
* 2- CONTRACT.
* 3- HYPERPIGMENT.
* 4- HYPOPIGMENT.
* 5-STRETCH .

ANATOMICAL CLASSIFICATION

* FACIAL AND NECK REGIONS.
* SCALP REGION.
* BREAST.
* TRUNK.
* AXILLA.
* UPPER EXTREMITY AND HAND.
* LOWER EXTREMITY AND FO
A

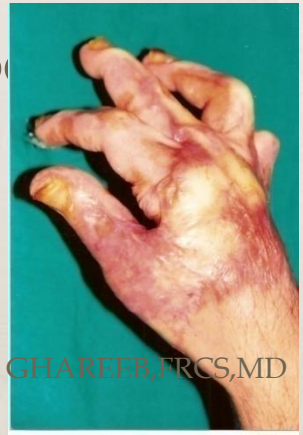

Z-PLASTY

Combination of procedures

Excision & Free Flaps

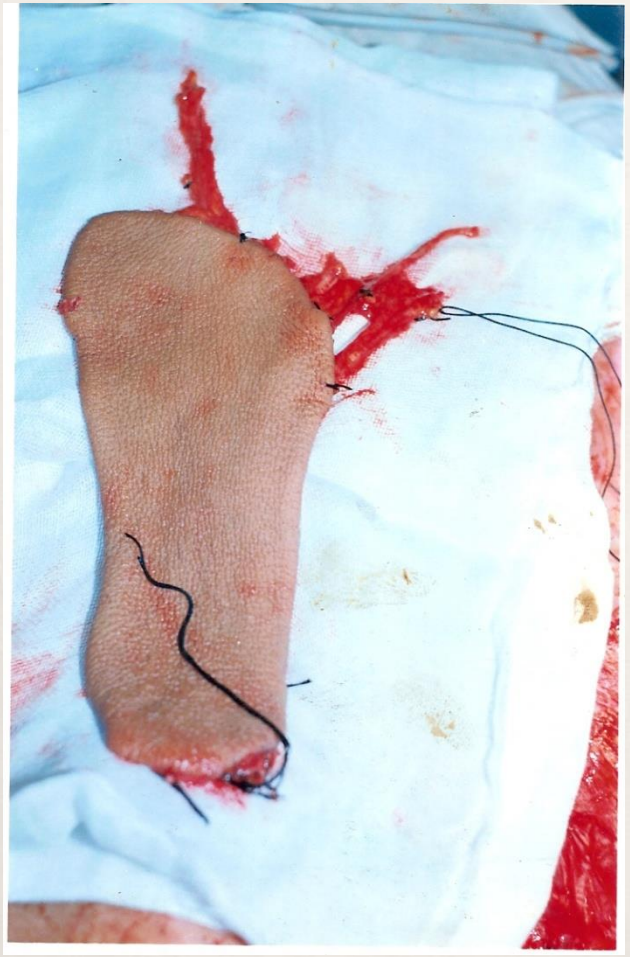

Microvascular surgery in burn deformity

EAR RECONSTRUCTION

Postburn hand deformity

Laser treatment of burns